Posterior Forearm and Hand: Cutaneous Nerve Distributions

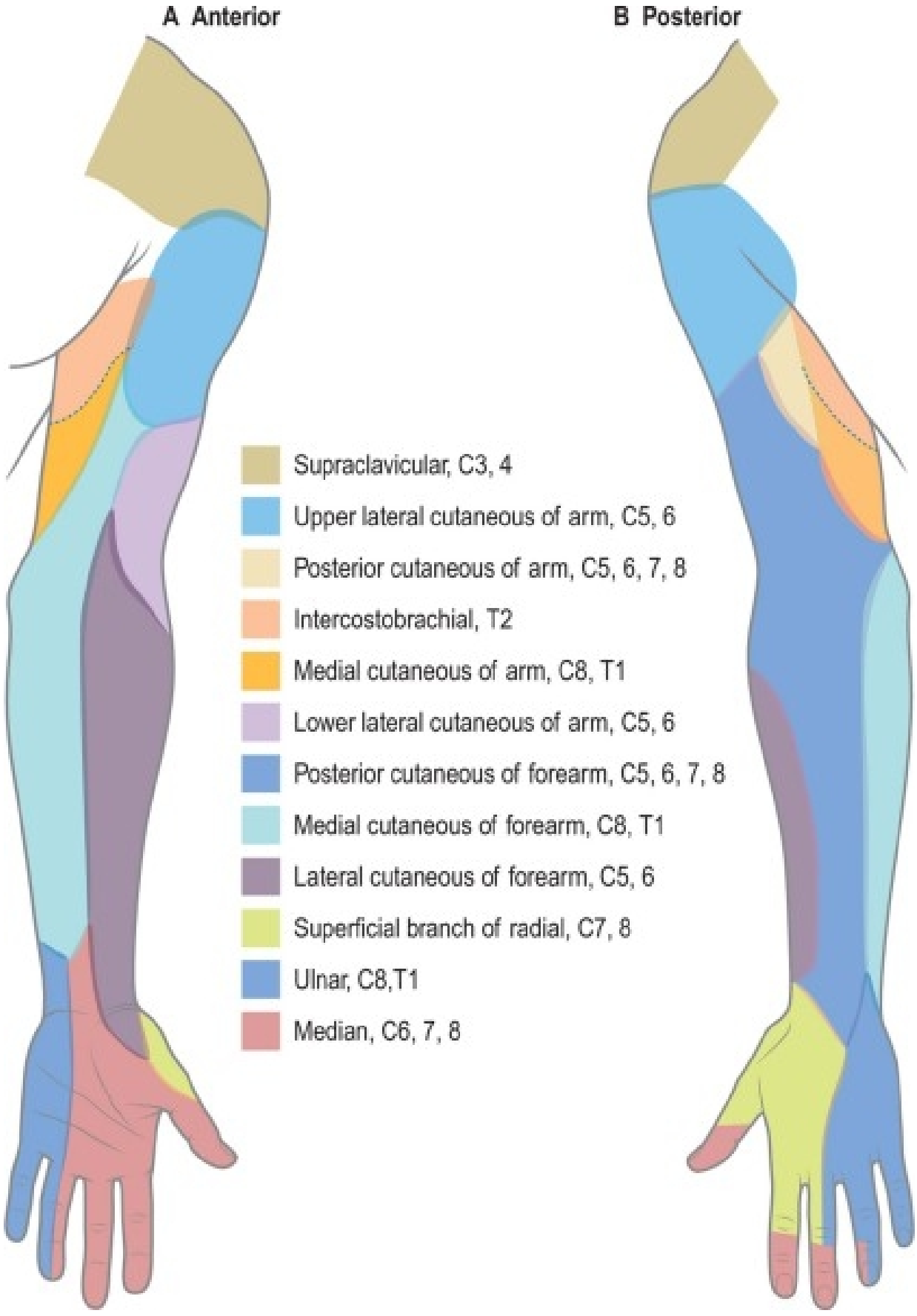

Posterior Forearm and Hand: Dermatomes

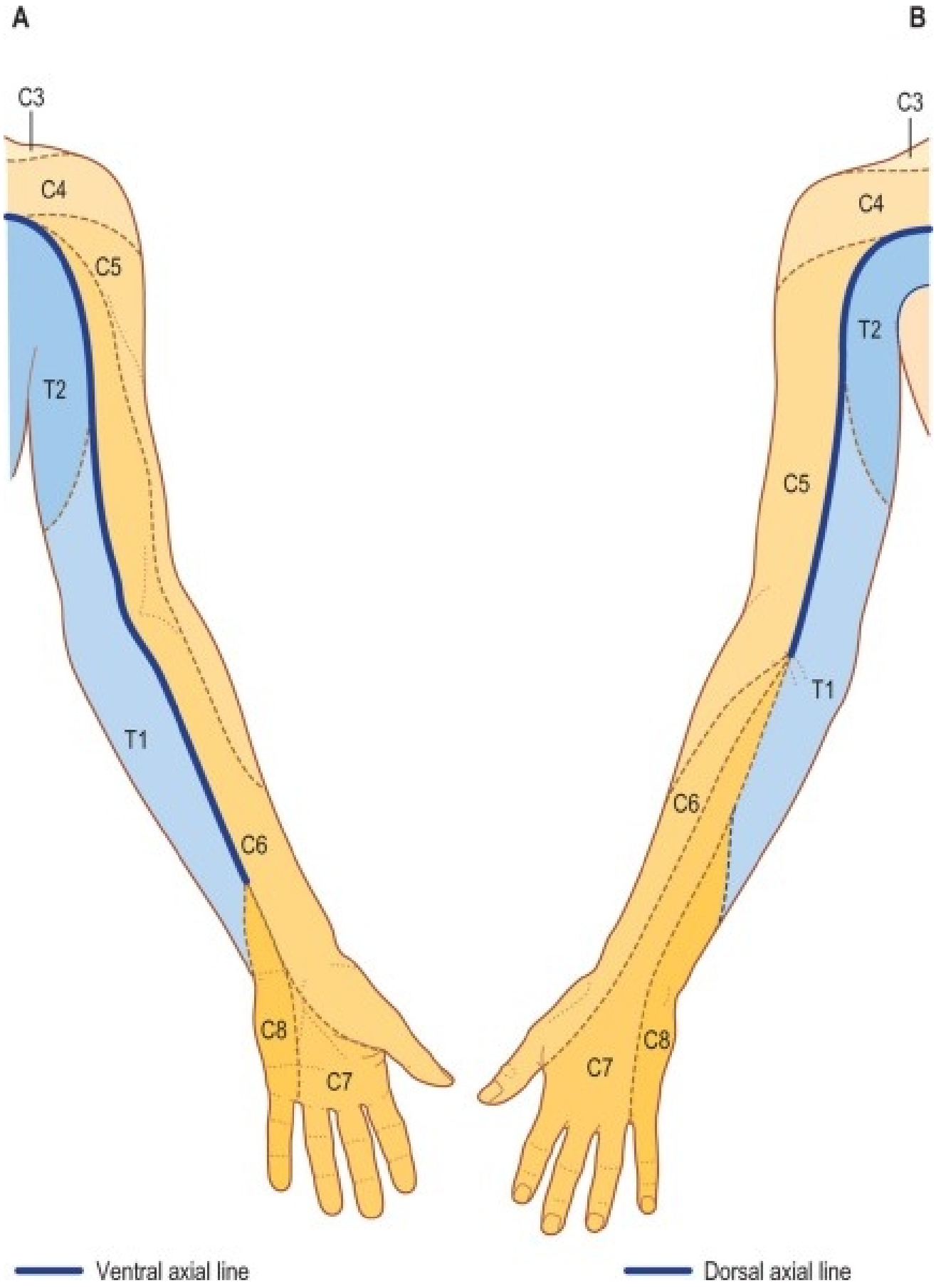

Posterior Forearm and Hand: Brachial Plexus

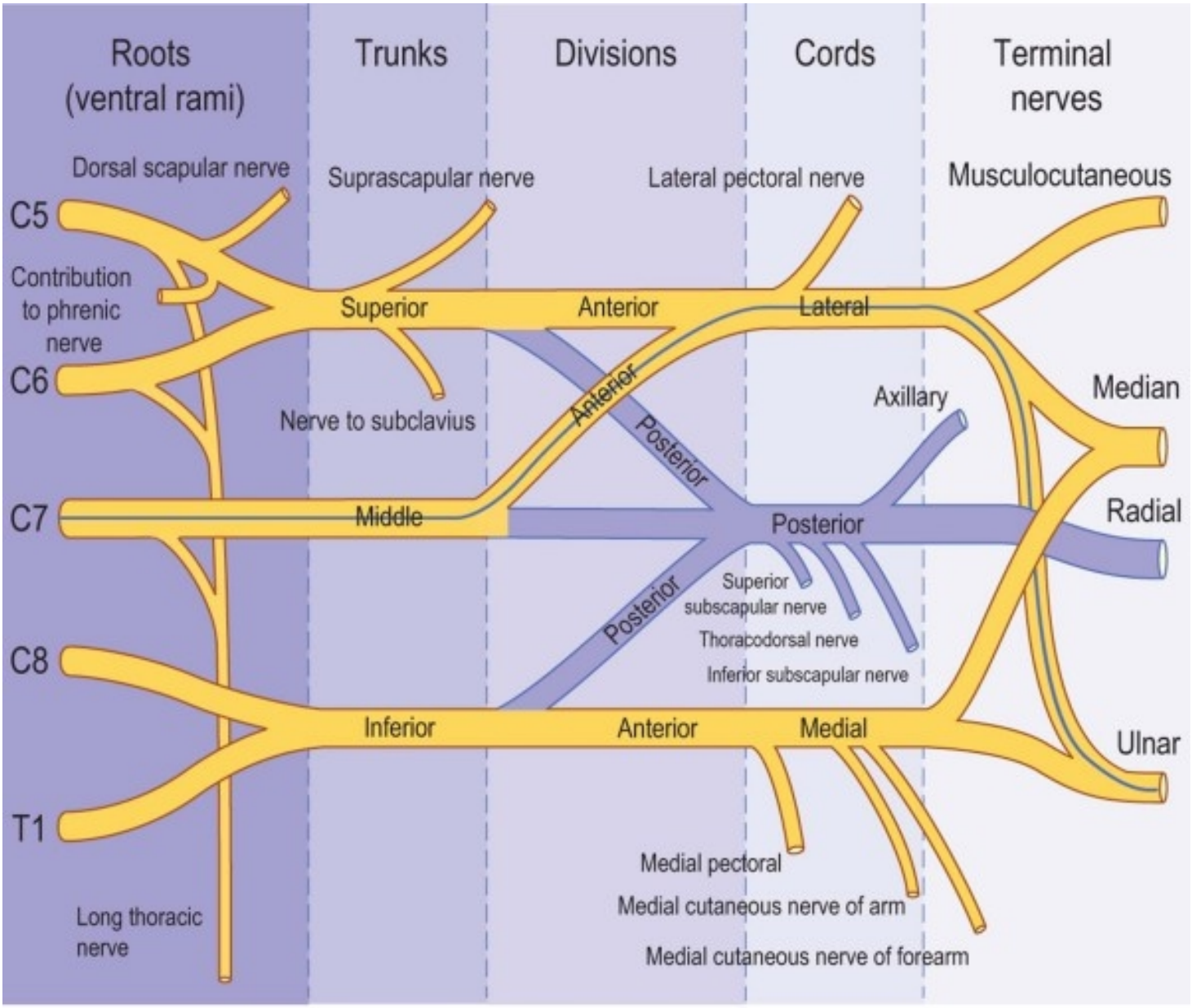

Posterior Forearm and Hand: Skeleton

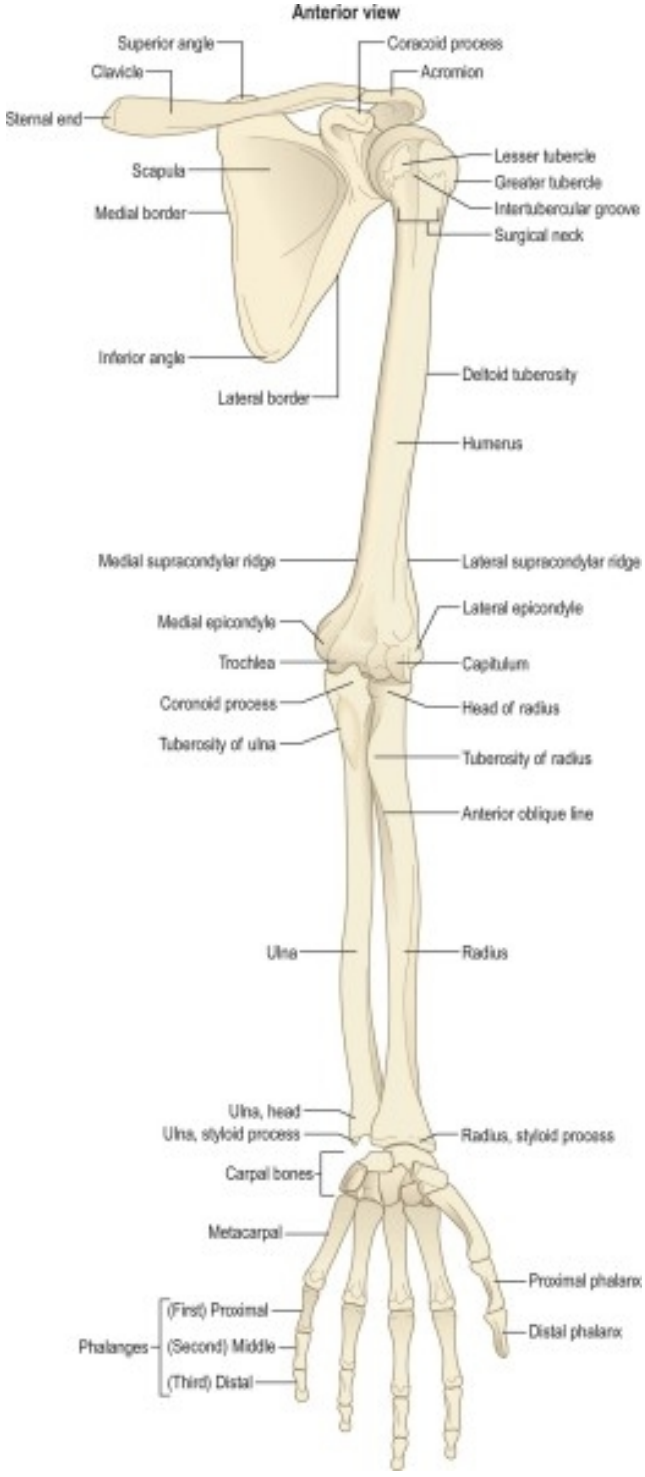

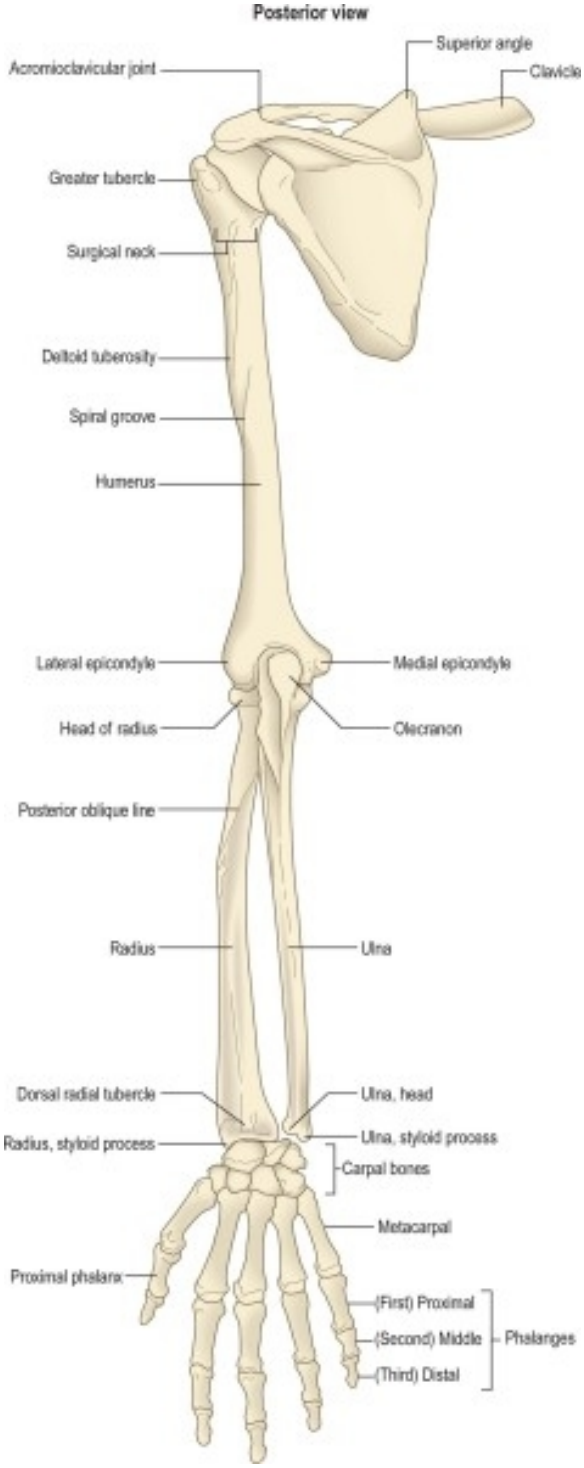

Posterior Forearm and Hand: Radial Nerve Distribution

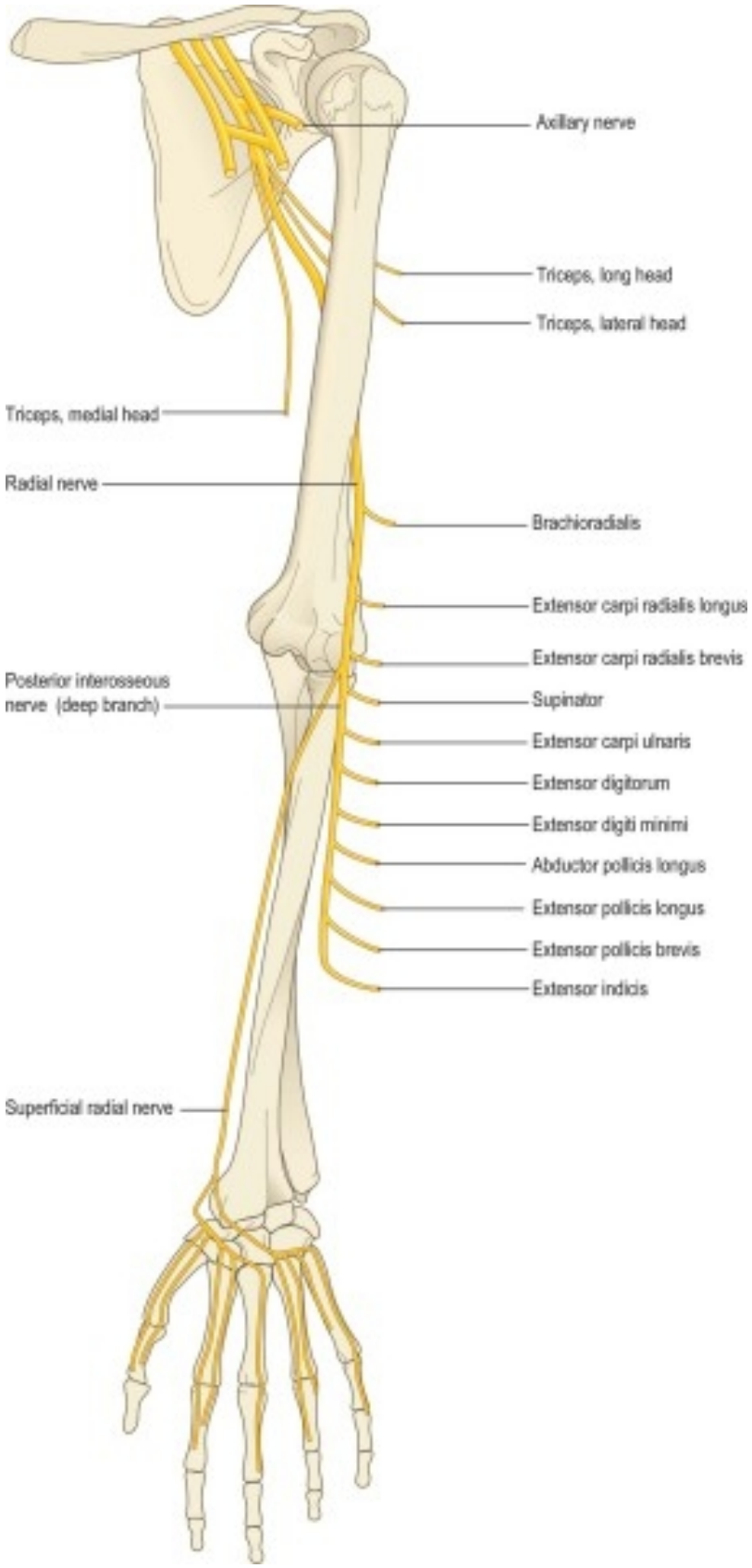

Posterior Forearm and Hand: Arterial Supply

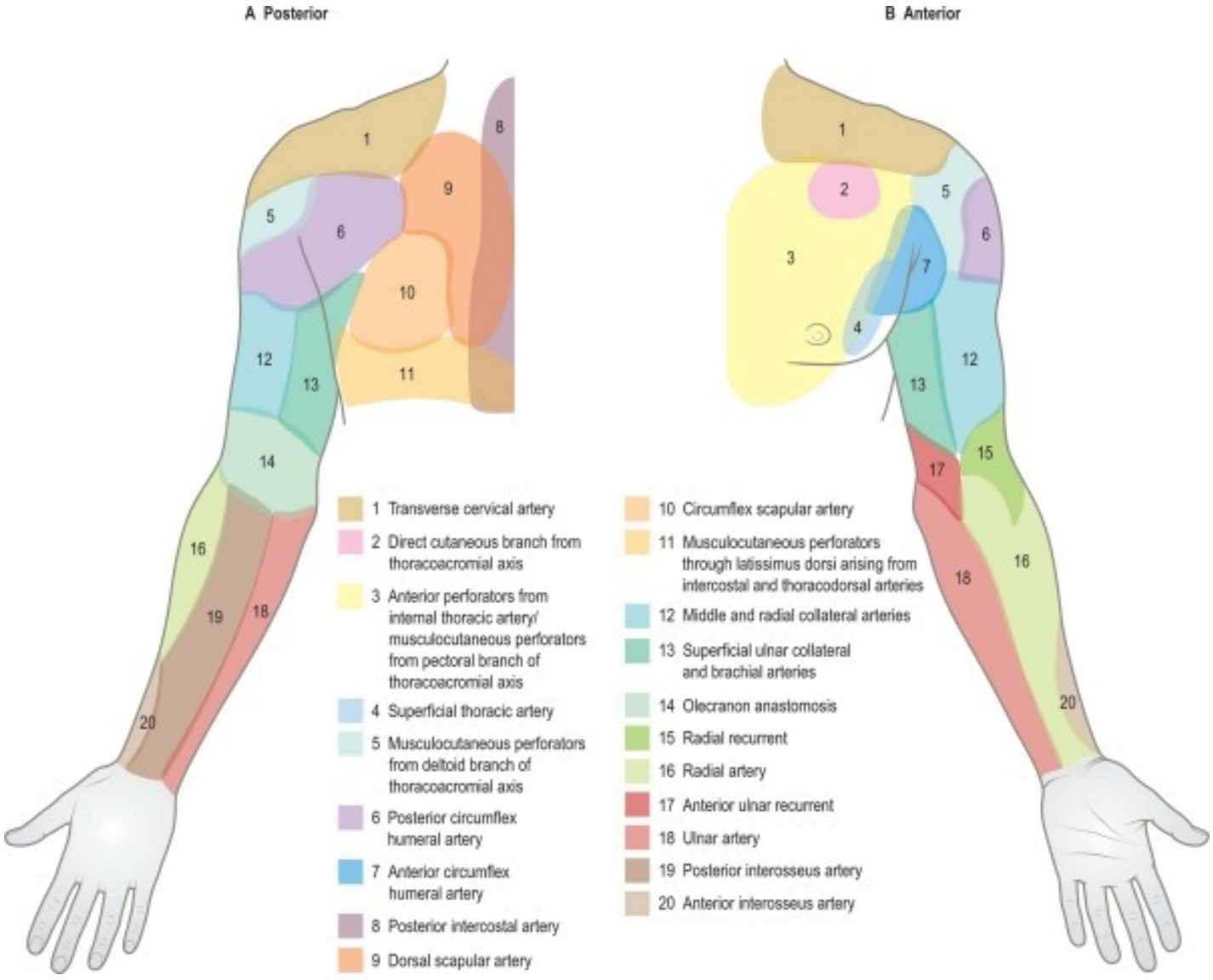

Posterior Forearm and Hand: Venous Supply

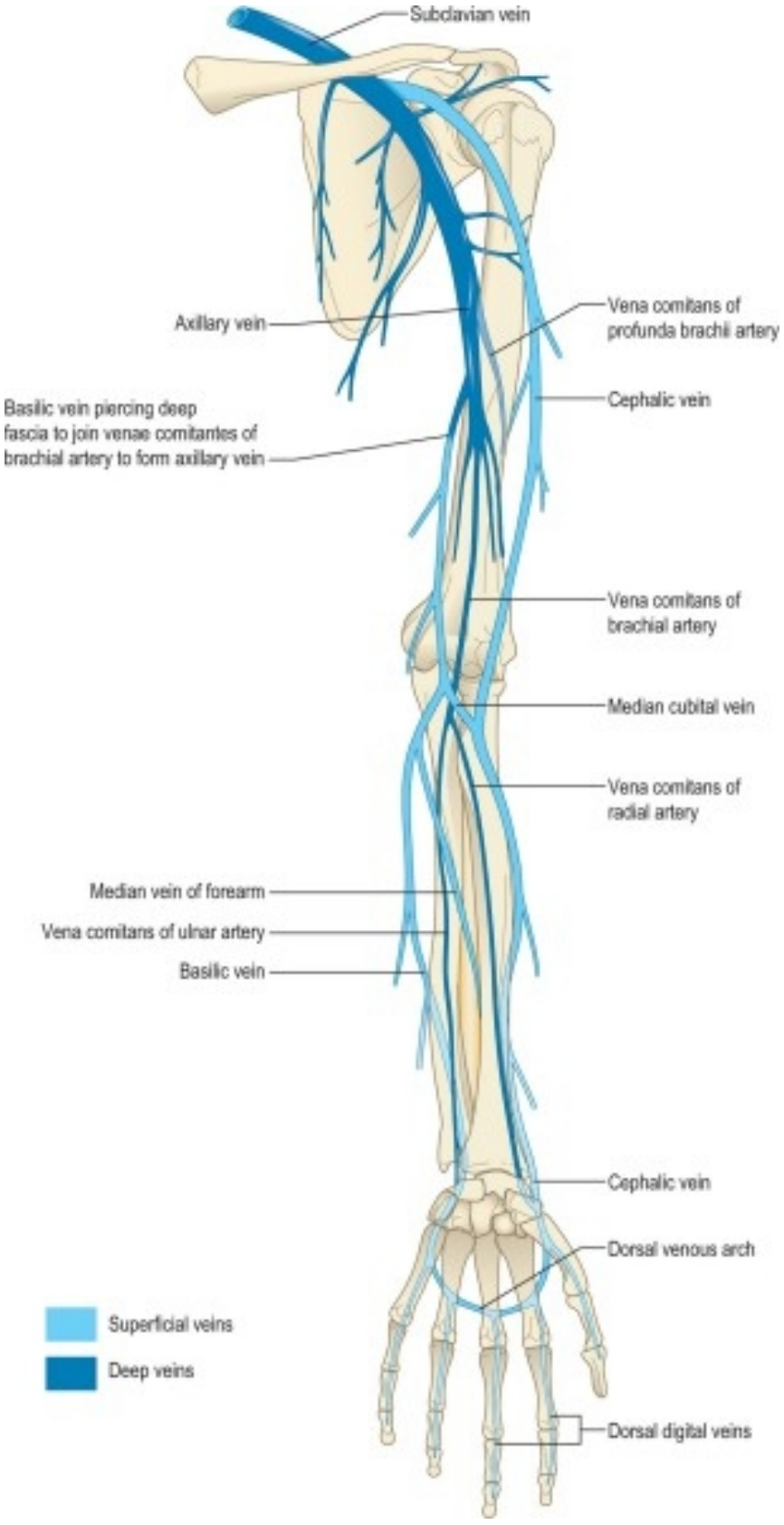

Posterior Forearm and Hand: Venous Supply

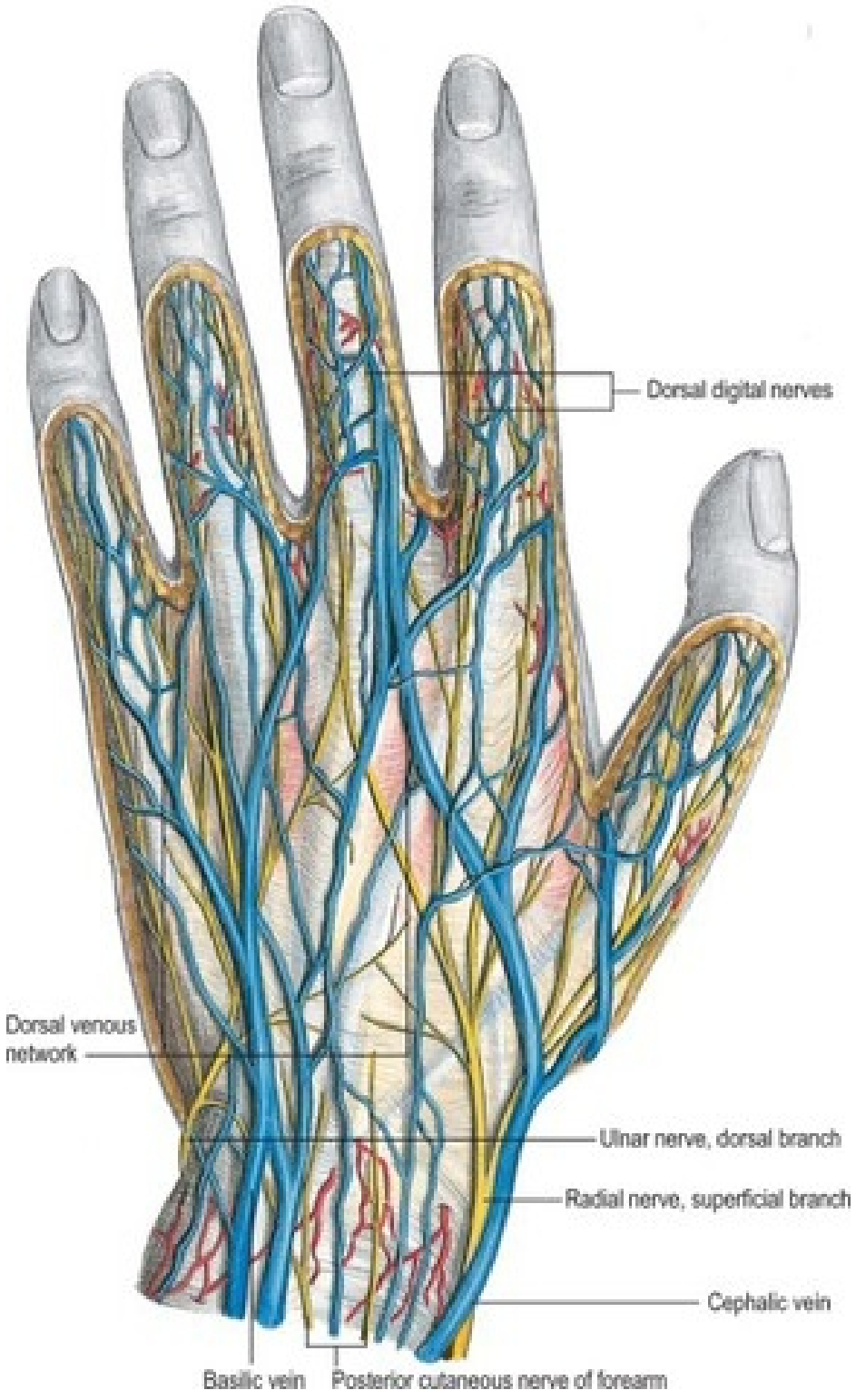

Posterior Forearm and Hand: Elbow

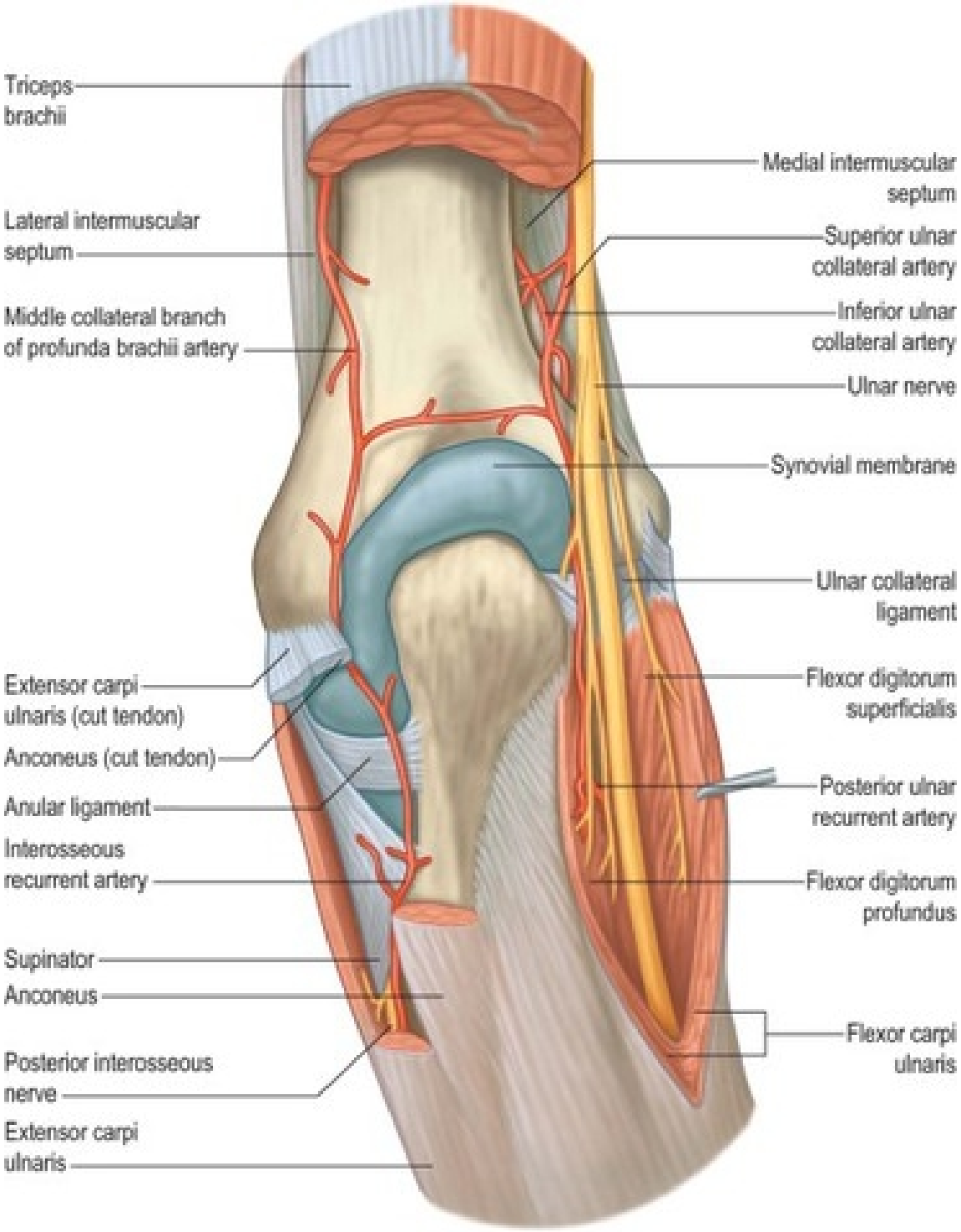

Posterior Forearm and Hand: Muscles

Posterior Forearm and Hand: Muscles

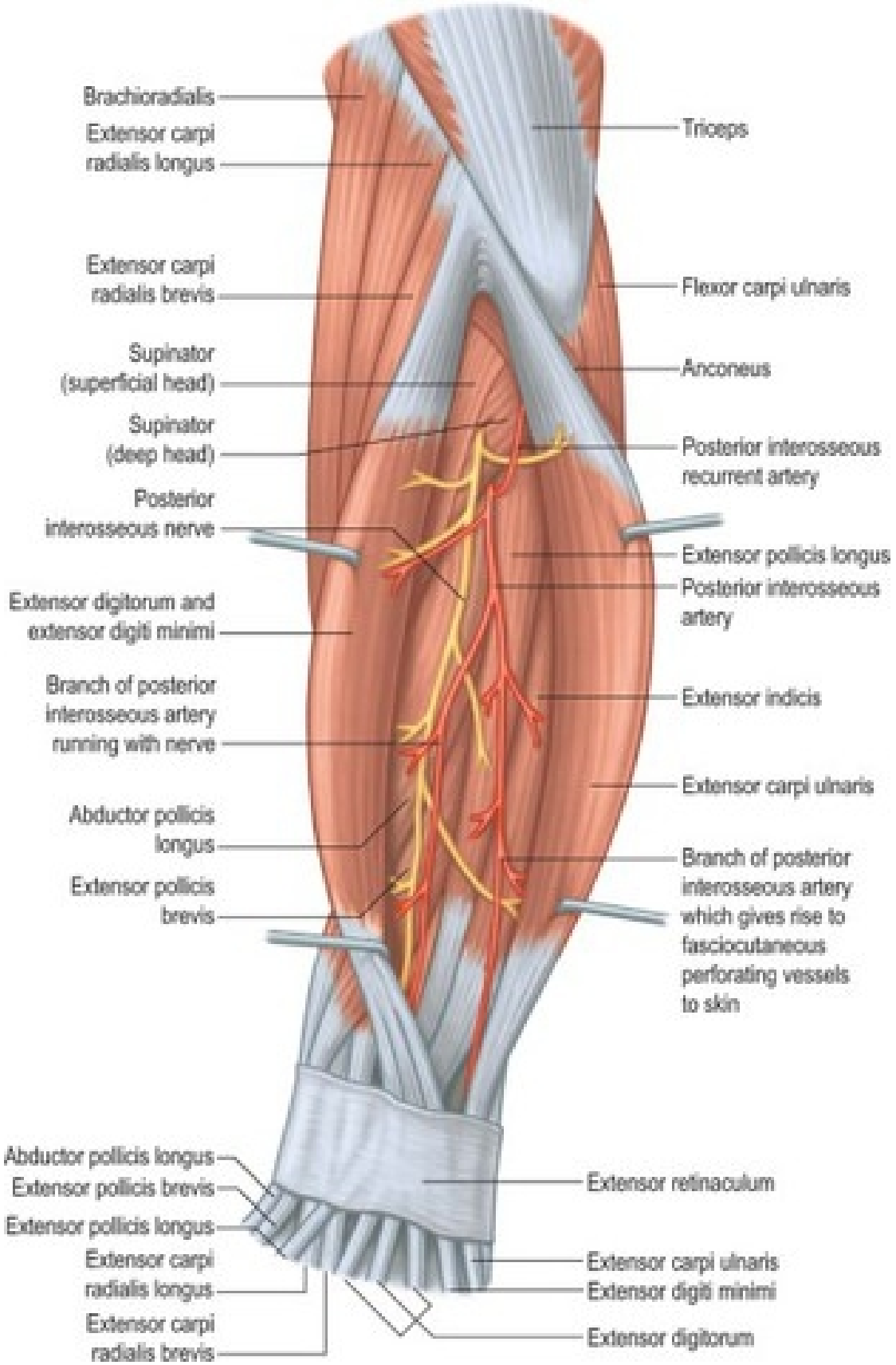

Posterior Forearm and Hand: Anatomical Snuffbox

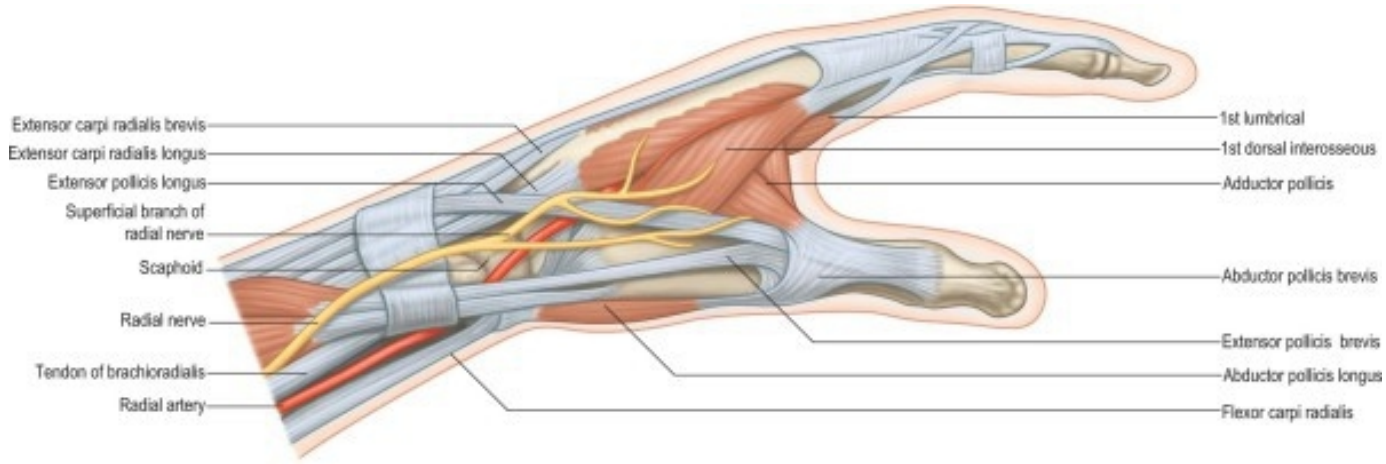

Posterior Forearm and Hand: Cross Sections

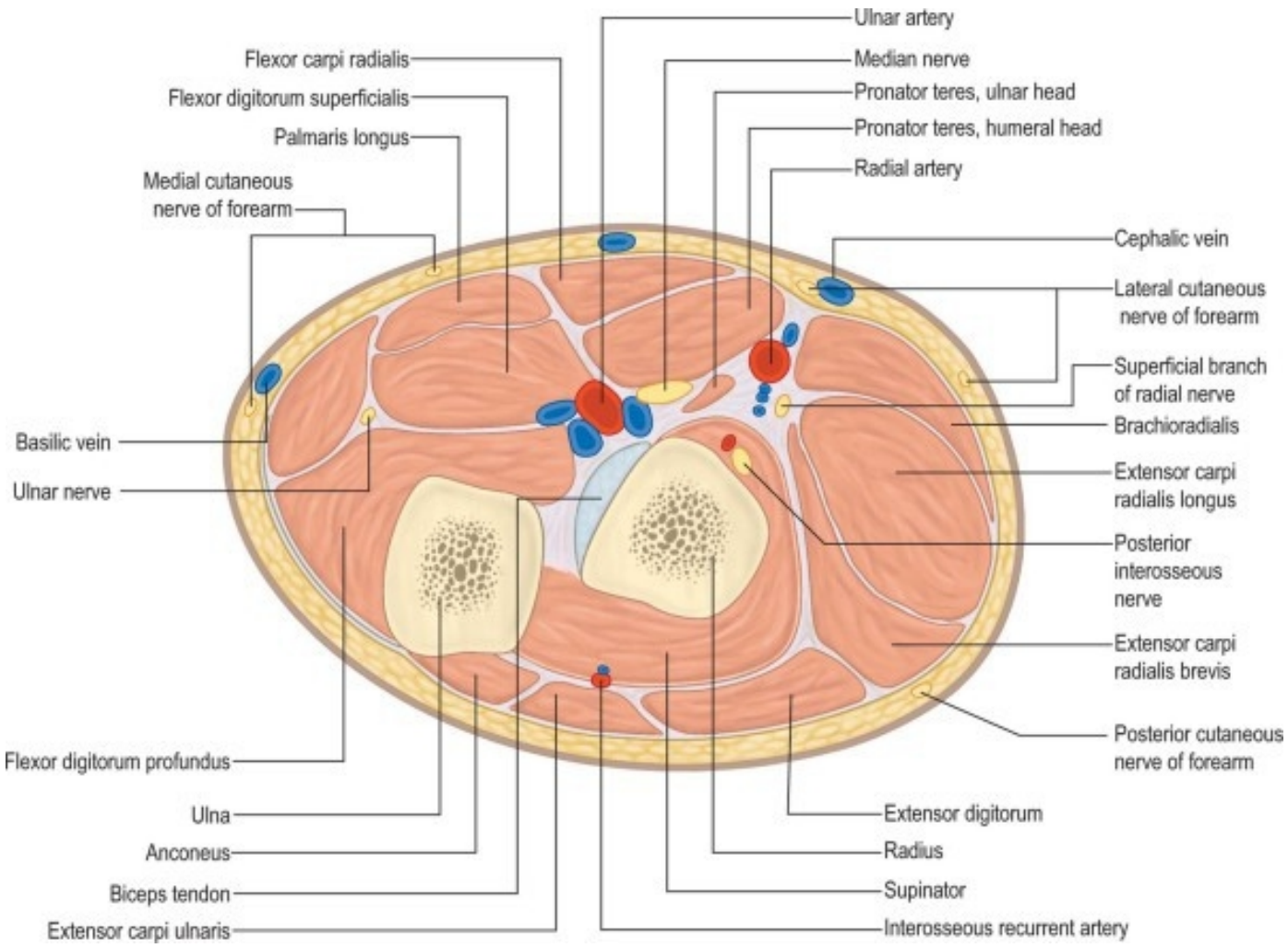
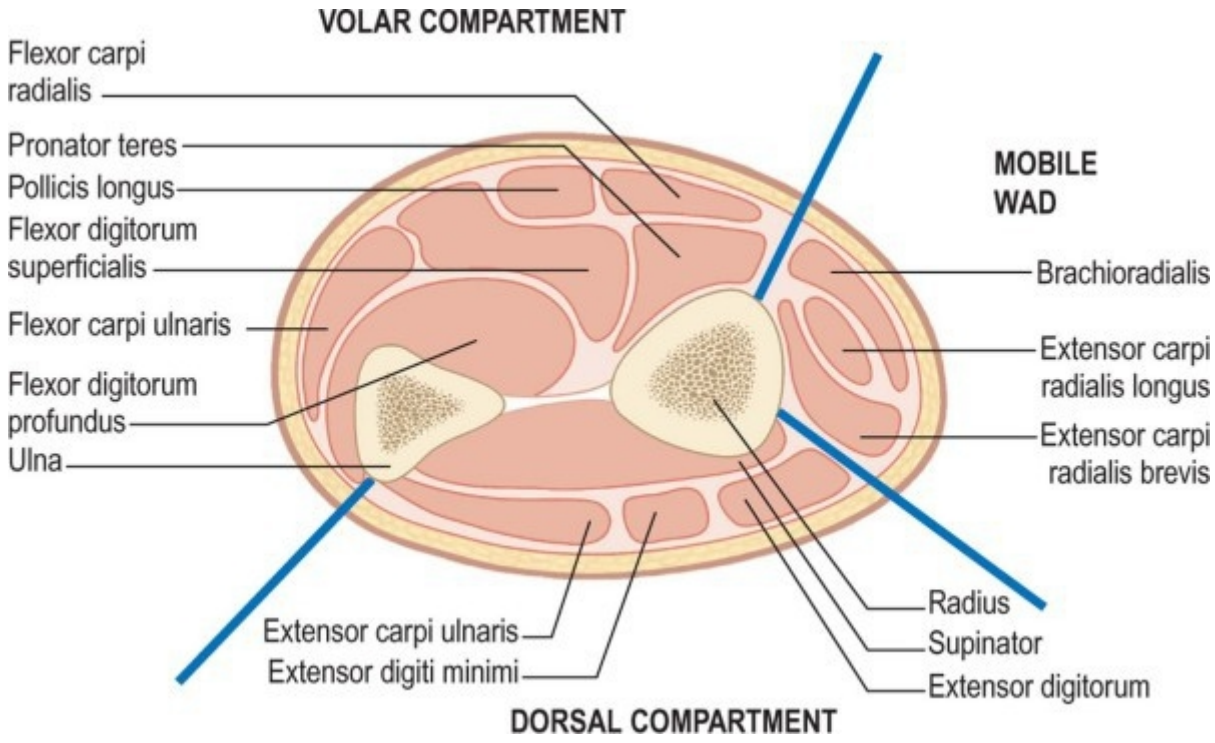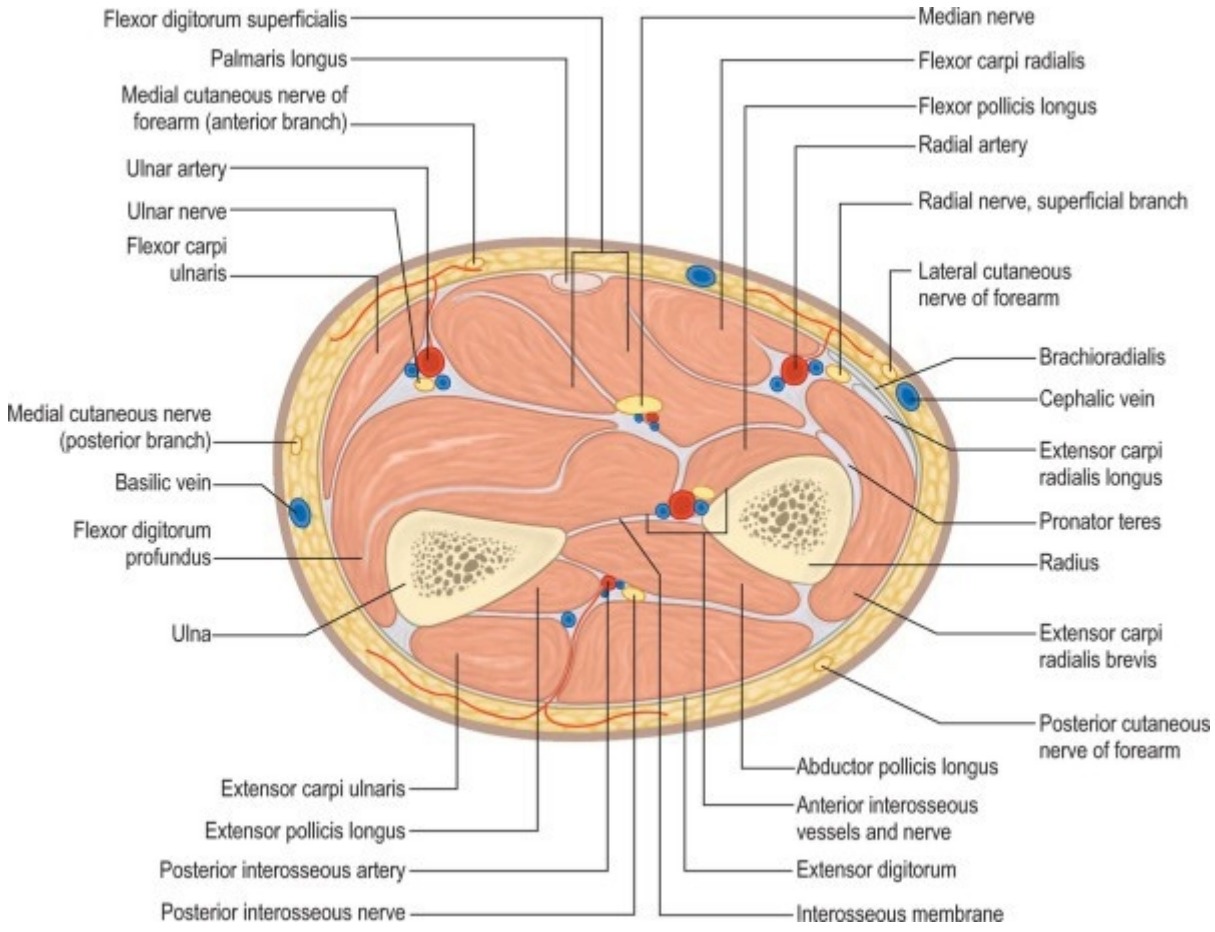
Posterior Forearm and Hand: Cross Sections