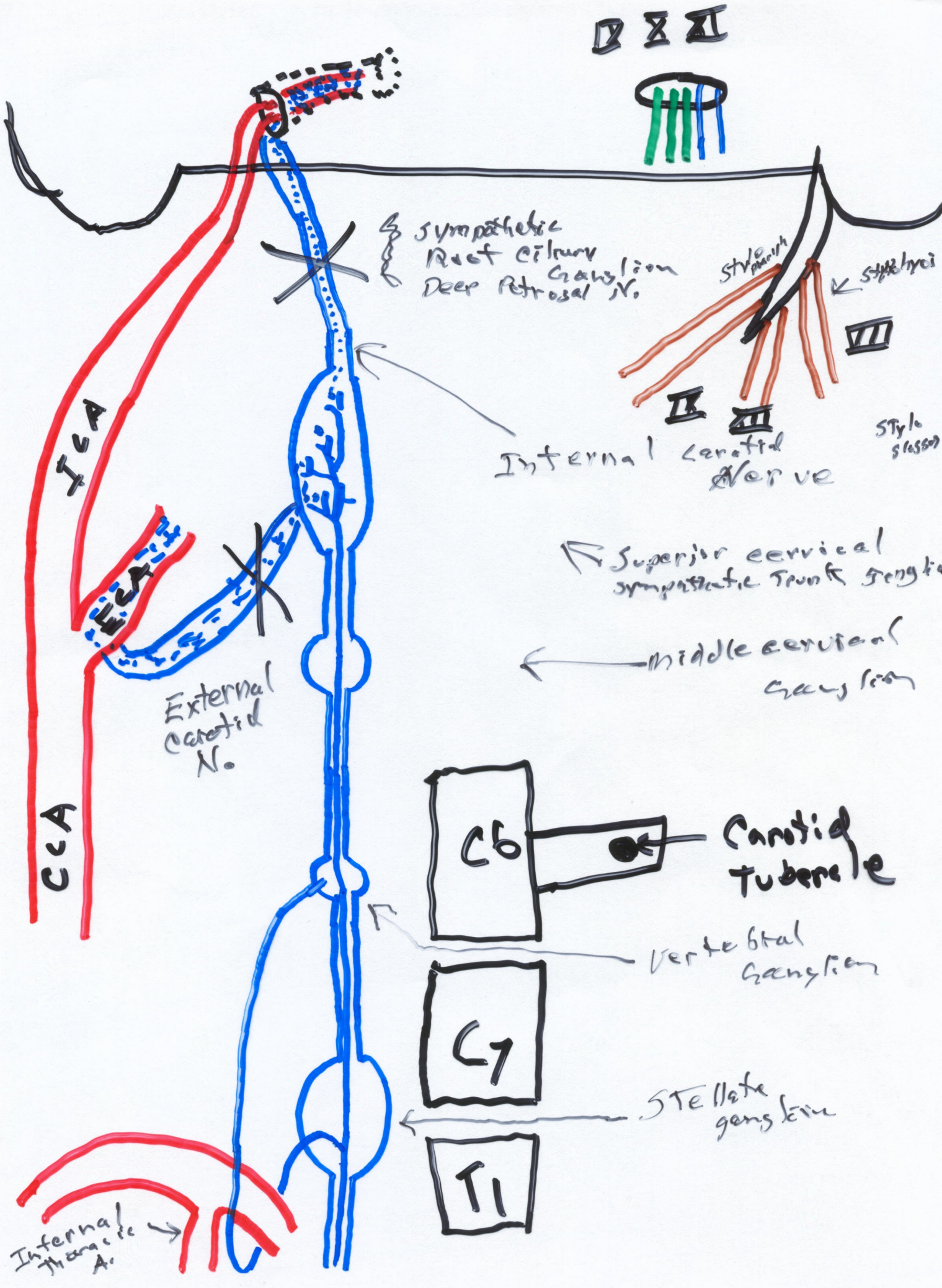
IX X XI
Sympathetic
Root ciliary
Ganglion
Deep Petrosal N.
Stylopharyngeus
Stylohyoid
VII
IX
XII
Styloglossus
Internal carotid nerve
ICA
ECA
Superior cervical sympathetic Trunk Ganglion
Middle cervical Ganglion
External carotid N.
CCA
C6
Carotid tubercle
Vertebral Ganglion
C7
Stellate ganglion
T1
Internal thoracic A.